Images in Pneumonology

Ruptured echinococcus cyst

Georgios Zacharis¹, MD Andreas Koulelidis¹, MD Argyris Tzouvelekis¹, MD, PhD Anastasia Oikonomou², MD, PhD Georgios Patlakas, MD³, PhD Demosthenes Bouros¹, MD, PhD

¹Department of Pneumonology, University Hospital of Alexandroupolis, Greece ²Department of Radiology, University Hospital of Alexandroupolis, Greece ³Department of Pneumonology, Komotini General Hospital, Greece A 19 year-old male who was a current smoker (15 pack/years) was referred for further evaluation of a cavity in the left lower lobe of the lung. Chest X-ray (image 1) and computed tomography scan (image 2) showed a huge cavity in the left lower lobe, containing cyst material but without an air-fluid level ("water-lily sign", arrow). With the suspicion of a ruptured echinococcal cyst the patient underwent surgery. Histological examination showed the presence of a typical hydatid cyst surrounded by a thick fibrous capsule (image 3, showing the dense outer laminated layer of the hydatid cyst, H and E, X 600). The patient was subsequently discharged with clinical and radiological improvement (image 4).

IMAGES IN PNEUMONOLOGY

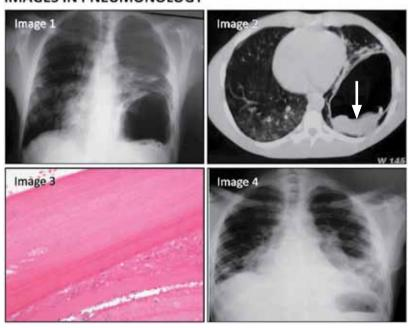

Correspondence to:

Argyris Tzouvelekis Department of Pneumonology, University Hospital of Alexandroupolis, 681 00 Alexandroupolis, Greece E-mail: atzouvelekis@yahoo.gr